

AWARD NUMBER: W81XWH-13-1-0494

TITLE: Tinnitus Multimodal Imaging

PRINCIPAL INVESTIGATOR: Steven Wan Cheung

CONTRACTING ORGANIZATION:

UNIVERSITY OF CALIFORNIA, SAN FRANCISCO  
SAN FRANCISCO CA 94103-4249

REPORT DATE: October 2015

TYPE OF REPORT: Annual

PREPARED FOR: U.S. Army Medical Research and Materiel Command  
Fort Detrick, Maryland 21702-5012

DISTRIBUTION STATEMENT: Approved for Public Release;  
Distribution Unlimited

The views, opinions and/or findings contained in this report are those of the author(s) and should not be construed as an official Department of the Army position, policy or decision unless so designated by other documentation.

# REPORT DOCUMENTATION PAGE

*Form Approved  
OMB No. 0704-0188*

Public reporting burden for this collection of information is estimated to average 1 hour per response, including the time for reviewing instructions, searching existing data sources, gathering and maintaining the data needed, and completing and reviewing this collection of information. Send comments regarding this burden estimate or any other aspect of this collection of information, including suggestions for reducing this burden to Department of Defense, Washington Headquarters Services, Directorate for Information Operations and Reports (0704-0188), 1215 Jefferson Davis Highway, Suite 1204, Arlington, VA 22202-4302. Respondents should be aware that notwithstanding any other provision of law, no person shall be subject to any penalty for failing to comply with a collection of information if it does not display a currently valid OMB control number. **PLEASE DO NOT RETURN YOUR FORM TO THE ABOVE ADDRESS.**

<b>1. REPORT DATE</b> October 2015		<b>2. REPORT TYPE</b> Annual		<b>3. DATES COVERED</b> 30 Sep 2014 – 29 Sep 2015	
<b>4. TITLE AND SUBTITLE</b>  Tinnitus Multimodal Imaging				<b>5a. CONTRACT NUMBER</b> W81XWH-13-1-0494	
				<b>5b. GRANT NUMBER</b>	
				<b>5c. PROGRAM ELEMENT NUMBER</b>	
<b>6. AUTHOR(S)</b>  Steven W. Cheung Srikantan S. Nagarajan  E-Mail: Steven.Cheung@ucsf.edu				<b>5d. PROJECT NUMBER</b>	
				<b>5e. TASK NUMBER</b>	
				<b>5f. WORK UNIT NUMBER</b>	
<b>7. PERFORMING ORGANIZATION NAME(S) AND ADDRESS(ES)</b>  UNIVERSITY OF CALIFORNIA, SAN FRANCISCO 1855 FOLSOM ST STE 425 SAN FRANCISCO CA 94103-4249				<b>8. PERFORMING ORGANIZATION REPORT NUMBER</b>	
<b>9. SPONSORING / MONITORING AGENCY NAME(S) AND ADDRESS(ES)</b>  U.S. Army Medical Research and Materiel Command Fort Detrick, Maryland 21702-5012				<b>10. SPONSOR/MONITOR'S ACRONYM(S)</b>	
				<b>11. SPONSOR/MONITOR'S REPORT NUMBER(S)</b>	
<b>12. DISTRIBUTION / AVAILABILITY STATEMENT</b>  Approved for Public Release; Distribution Unlimited					
<b>13. SUPPLEMENTARY NOTES</b>					
<b>14. ABSTRACT</b>  Tinnitus is a common auditory perceptual disorder whose neural substrates are under intense debate. This project takes a multimodal imaging approach to better understand whole brain network connectivity abnormalities. Resting-state fMRI reveals increased corticostriatal connectivity isolated to area LC of the caudate, which is positioned at the junction of the head and body of the nucleus. Other patterns of increased connectivity include caudate head with cingulate gyrus of the default mode network. Those findings provide further evidence to support the striatal gating model of tinnitus, where dysfunctionally permissive area LC enables auditory phantoms to reach perceptual awareness. Magnetoencephalographic resting-state functional connectivity imaging (MEGI) in tinnitus subjects in the alpha-band shows increased connectivity in bilateral middle frontal gyrus (MFG), left postcentral gyrus, and left inferior parietal lobule. 7T MR spectroscopic imaging (MRSI) methods have successful capture of distinct GABA signals in the caudate nucleus and auditory cortices reliably.					
<b>15. SUBJECT TERMS</b>  Tinnitus; Multimodal Imaging; fMRI; Magnetoencephalographic Imaging; MR Spectroscopic Imaging; Tinnitus Handicap					
<b>16. SECURITY CLASSIFICATION OF:</b>			<b>17. LIMITATION OF ABSTRACT</b>  Unclassified	<b>18. NUMBER OF PAGES</b>  25	<b>19a. NAME OF RESPONSIBLE PERSON</b> USAMRMC
<b>a. REPORT</b> Unclassified	<b>b. ABSTRACT</b> Unclassified	<b>c. THIS PAGE</b> Unclassified			<b>19b. TELEPHONE NUMBER (include area code)</b>

## **Table of Contents**

	<u>Page</u>
1. INTRODUCTION:.....	4
2. KEYWORDS: .....	4
3. ACCOMPLISHMENTS: .....	4
4. IMPACT: .....	11
5. CHANGES/PROBLEMS:.....	11
6. PRODUCTS:.....	12
7. PARTICIPANTS & OTHER COLLABORATING ORGANIZATIONS .....	13
8. SPECIAL REPORTING REQUIREMENTS: .....	15
9. APPENDICES:.....	15

## **1. INTRODUCTION:**

The overall objective of this research project is to test specific predictions that emerge from a novel basal ganglia-centric tinnitus model by evaluating functional connectivity of the striatum to related auditory brain structures and of neural oscillations in auditory cortex, neurotransmitter (Glutamate and GABA) expression levels in the striatum and auditory cortex, and morphologic microstructure of the dorsal and ventral striatum, in three human cohorts:

- COHORT 1 - mild to moderate high frequency hearing loss with tinnitus
- COHORT 2 - mild to moderate high frequency hearing loss without tinnitus
- COHORT 3 - normal to mild high frequency hearing loss without tinnitus

We plan 3T functional magnetic resonance imaging, magnetoencephalographic imaging, 7T magnetic resonance spectroscopic imaging, and 7T structural MRI.

## **2. KEYWORDS:**

Tinnitus; Multimodal Imaging; fMRI; Magnetoencephalographic Imaging; MR Spectroscopic Imaging; Tinnitus Handicap Inventory.

## **3. ACCOMPLISHMENTS:**

**What were the major goals of the project?**

### Specific Aims (SA)

Specific aim 1 will assess basal ganglia and auditory cortical functional connectivity in tinnitus and its association with level of distress using resting-state fMRI.

SA1a: To determine if the dorsal striatum has abnormal functional connectivity with auditory cortex in tinnitus.

SA1b: To determine if the ventral striatum has abnormal functional connectivity to limbic structures that is related to tinnitus distress.

This aim is 75% complete. Our first manuscript, 'Increased striatal functional connectivity with auditory cortex in tinnitus,' has been

published in Frontiers in Human Neuroscience  
(<http://dx.doi.org/10.3389/fnhum.2015.00568>).

Specific aim 2 will examine the profile of functional connectivity of auditory cortical oscillations with the rest of the brain in tinnitus using MEGI.

SA2a: To determine if functional connectivity relationships of neural oscillations in auditory cortex are abnormal in tinnitus.

This aim is 65% complete. We have completed two-thirds of our recruitment target, and are currently analyzing this data set for publication.

Specific aim 3 will assess the balance of neurotransmitter levels of the basal ganglia and auditory cortex using MRSI and the microstructure of the basal ganglia using structural MRI in tinnitus.

SA3a: To determine if the striatum and auditory cortex have an abnormal balance of excitation and inhibition in tinnitus by measuring GABA and Glutamate levels.

SA3b: To determine if the microstructure of the dorsal or ventral striatum is abnormal in tinnitus.

This aim is 50% complete. We have ongoing data collection in tinnitus and control subjects, and improved data quality and reliability by refining MR acquisition sequences. Once our recruitment is complete, we will finish analysis of this data set for publication.

### **What was accomplished under these goals?**

Specific aim 1:

We have completed one study of resting-state fMRI comparing chronic tinnitus and control subjects. This paper is now published in Frontiers in Human Neuroscience (<http://dx.doi.org/10.3389/fnhum.2015.00568>). In this paper, we show chronic tinnitus subjects have increased functional connectivity between the area LC of the caudate nucleus and auditory cortices. This increased functional connectivity is independent of the hearing loss level within our tinnitus cohort. This provocative result provides strong support for our striatal model of tinnitus.



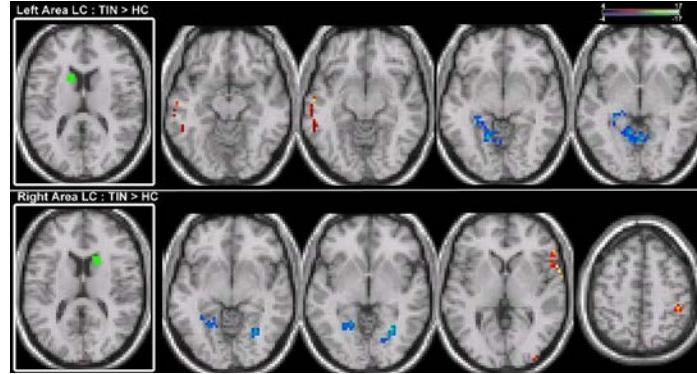

**Figure 1.** Comparison of tinnitus vs. control: area LC seeds (green). ANCOVA with hearing loss (HL) as a covariate (thresholded at 0.0075,  $k = 12$ ). (Top) Left LC chronic tinnitus resting-state connectivity is increased (red) with auditory regions of the middle temporal gyrus (MTG) and decreased (blue) with lingual gyrus and cerebellum (left-to-right,  $z = -14, -13, -8, -6$ ). (Bottom) Right LC chronic tinnitus resting-state connectivity is increased with auditory regions of the superior temporal gyrus (STG), middle occipital gyrus (MOG), and post-central gyrus (PoCG) and decreased with the lingual gyrus (left-to-right,  $z = -5, -2, 2, 52$ ). All coordinates are in MNI space and functional overlays (color bar =  $F$ -value) performed using MRICro.

Seed region	Targets : left hemisphere seed	$p$	Targets: right hemisphere seed	$p$	Target network
Area LC	↑ Left MTG (-58, -12, -13)	0.00740	↑ Right STG (62, 82)	0.00046	Auditory
	↓ Left lingual gyrus (-17, -59, -8)	0.00590	↓ Left lingual gyrus (-11, -58, -2)	0.00450	Visual
	↓ Left culmen (-14, -49, -6)	0.00680	↓ Right lingual gyrus (23, -63, -5) ↑ Right MOG (36, -95, 5)	0.00044 0.00680	Cerebellar Parietal
Caudate Head			↑ Right PoCG (44, -39, 52)	0.00210	
	↑ Right putamen (20, 7, -11)	0.00126	↓ Left culmen (-8, -59, -6)	0.00360	Cerebellar Basal Ganglia
	↑ Right MFG (3, 45, 47)	0.00240	↓ Right lingual gyrus (24, -65, -8)	0.00740	Visual
	↑ Right cingulate (5, 17, 47)	0.00520	↑ Left SFG (-3, 38, 54)	0.00720	Dorsal Pre-frontal
Nucleus Accumbens	↑ Right IPL (41, -40, 53)	0.00076	↑ Right IPL (42, -38, 51)	0.00110	Default mode network (DMN)
	↓ Right STG (65, -24, -1)	0.00600	↑ Left MTG (-60, -26, -12)	0.00650	Auditory
	↓ Right culmen (10, -55, 6)	0.00079	↑ Left SFG (-4, 52, -21)	0.00210	Orbital pre-frontal
	↓ Left lingual gyrus (-16, -55, 7)	0.00220	↑ Left PoCb (-12, -76, -23)	0.00400	Cerebellar
	↓ Right lingual gyrus (19, -69, 6)	0.00130	↑ Left lingual (-25, -76, -12)	0.00120	Visual
Primary Auditory Cortex	↓ Left IPL (-36, -44, 48)	0.00630	↑ Left IPL (-40, -38, 48)	0.00420	Parietal
	↑ Right anterior STG (52, 14, -25)	0.00740			Temporal pole
	↑ Left MTG (-65, -34, -6)	0.00730	↑ Left MTG (-60, -34, -7)	0.00740	Auditory
	↑ Left SFG (-8, 56, -21)	0.00210	↑ Left SFG (-6, 55, -21)	0.00230	Orbital pre-frontal
	↑ Left PoCb (-11, -79, -21)	0.00650			Cerebellar
	↑ Right PHCG (27, 3, -13)	0.00210			Hippocampal
	↑ Left lingual gyrus (-29, -82, -11)	0.00330	↑ Right MOG (50, -70, -12)	0.00710	Visual
			↑ Right PoCG (64, -24, 18)	0.00730	Parietal

Target regions for the four different seed regions (area LC, CH, NA, and A1) are shown for each hemisphere. Target regions are organized by the target network shown in the last column. SFG, superior frontal gyrus; IPL, inferior parietal lobe; MTG, middle temporal gyrus; MOG, middle occipital gyrus; PoCG, post-central gyrus; STG, superior temporal gyrus; MFG, middle frontal gyrus; PHCG, parahippocampal gyrus; PoCb, posterior cerebellum.

Table 1. Target region locations (labels for local maxima and  $x$ ,  $y$ ,  $z$  coordinates),  $p$ -value at the local maxima and cluster size (in voxels) from a group comparison between patients with chronic tinnitus and matched controls, with hearing loss level as a covariate.

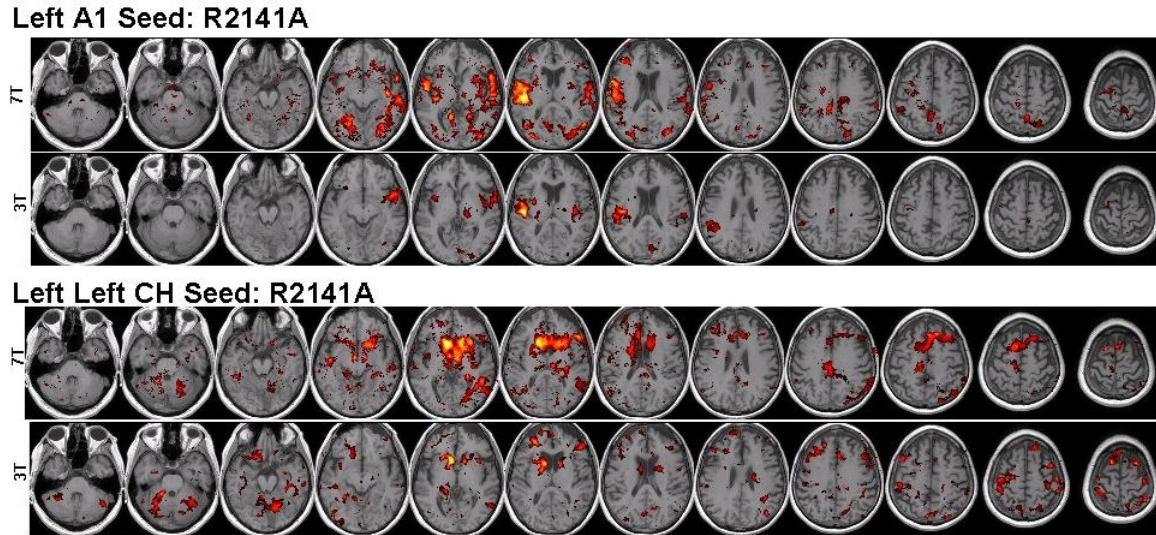

Figure 2: Comparison between functional connectivity derived from 3T and 7T data for primary auditory cortex (A1) and caudate head (CH) seeds. A) Seeded connectivity for left A1, and B) Seeded connectivity for left CH. 3T and 7T maps are thresholded at the same connectivity level. 7T data shows greater sensitivity, with more regions exhibiting connectivity to the seed.

For year 3, we will compare functional connectivity using both 3T and 7T MR technologies to detail and extend our initial findings, and examine reliability of correlations between imaging and tinnitus distress measurements.

Specific aim 2:

We have completed data collection and analysis in one set of tinnitus and control subjects using magnetoencephalographic imaging (MEGI). Manuscript preparation is in progress.

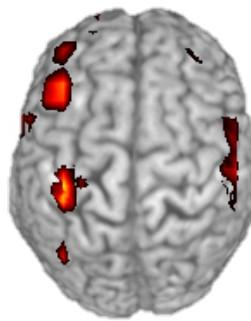

Figure 3. Resting-state alpha-band (10Hz) MEGI functional connectivity in tinnitus patients compared to healthy controls, corrected for multiple comparisons and thresholded at a false discovery rate of 10%, shows regions with increased functional connectivity in bilateral middle frontal gyrus (MFG), left postcentral gyrus and left inferior parietal lobule. As highlighted by this image, MEGI is complementary to resting-state fMRI and demonstrates abnormal neural oscillatory network connectivity in tinnitus.

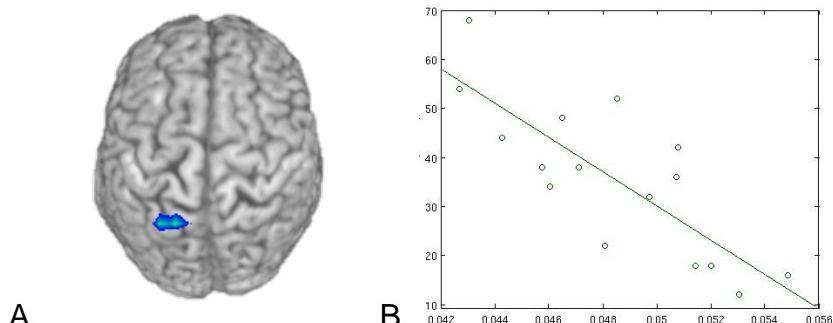

Figure 4. A) Significant negative associations between THI scores and regional imaginary coherence were identified for the tinnitus group in the left superior parietal lobule (SPL, blue color). B) Scatter plot showing correlations between MEGI derived functional connectivity strength and THI scores in tinnitus patients.

For year 3, we will continue to collect MEGI data in a second set of tinnitus subjects and controls, both with mild-to-moderate high frequency sensorineural hearing loss. We will also be analyzing cortical response latencies and amplitudes to pure tones in the MEGI data.

### Specific aim 3:

We have been collecting GABA MR-Spectroscopy data in tinnitus and control subjects in 7T MRI. We have refined our methods for collection of GABA data in caudate nucleus and auditory cortex. We have analyzable data in 26 tinnitus subjects, and will be completing data collection in 7T this coming year. We have also collected high-resolution 7T structural MRI data that enables us to perform quantitative morphometric analyses.

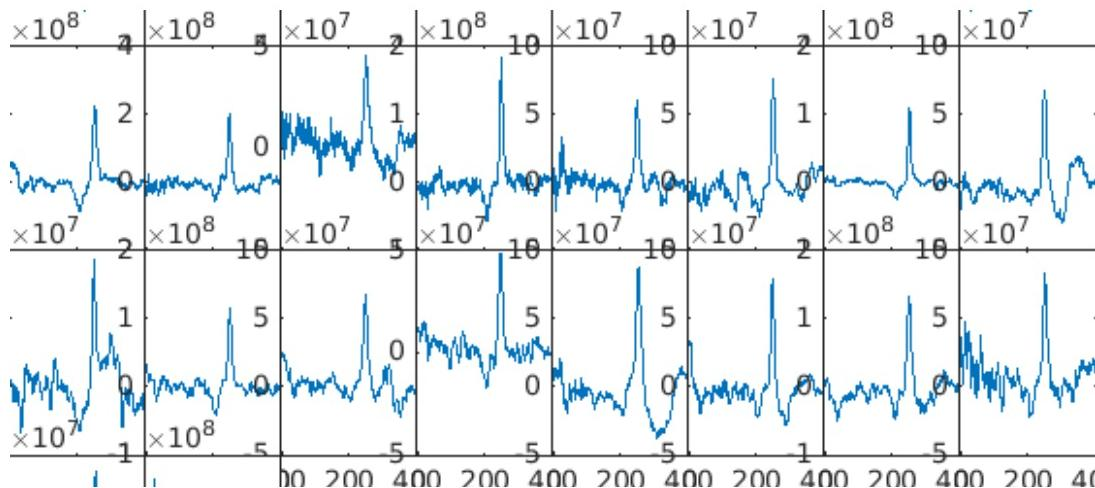

Figure 5. Representative data from 16 tinnitus subjects with 7T GABA MR-spectroscopic imaging peaks extracted from the left caudate nucleus. The GABA peak is clearly identifiable at 3ppm in all of these subjects, made possible by high resolution scanning methods that were developed for high-field (7T) spectroscopic imaging of tinnitus.

For year 3, we will address our initial hypothesis of abnormal GABA expression in basal ganglia and auditory cortex in tinnitus. The early MR spectroscopic data are supportive.

### What opportunities for training and professional development has the project provided?

The project has provided training and professional development for several members of the study team. Two research associates, Ms. Danielle Mizuiri and Mr. Garrett Coleman, are actively engaged in optimizing subject recruitment and imaging data collection (MRI and MEG). We have also trained Otolaryngology-Head and Neck Surgery clinicians (Dr. Seth Pross, Neurotology Fellow, Johns

Hopkins University) and (Dr. Jolie Chang, Assistant Professor, UCSF) on tinnitus imaging research. Dr. Chang was awarded a Junior Faculty Development Award from the Triological Society to support MEGI studies on hearing disorders. A junior scientist from UCSF Audiology, Dr. Jennifer Henderson-Sabes, joined the study team to accelerate subject accrual. Three postdoctoral junior scientists have been trained on fMRI, MRSI and MEGI data acquisition and analysis. Dr. Leighton Hinkley is a junior scientist at UCSF who has been leading the analysis of resting-state fMRI data in 3T and 7T scanners. Dr. Yan Li is a staff scientist who is developing MR acquisition sequences for GABA-MRSI in 7T MR scanners. Dr. Carly Demopoulos is a postdoctoral fellow who is leading the analysis of resting-state MEGI. She is also a certified neuropsychologist who is involved in screening and behavioral assessment of all study subjects. She will soon transition to an independent junior scientist position at UCSF. All three junior scientists work closely with other postdoctoral fellows on data integration across multiple imaging modalities and behavioral assessments. All team members are supervised by the PI and Co-Investigator, Dr. Srikantan Nagarajan, to ensure appropriate progress on all aspects of the project. The study team holds monthly meetings to assess recruitment status, imaging results, and information dissemination. There are weekly seminars and journal clubs for scientists on the team to enrich intellectual development. In the coming year, as we publicized results from our project, study team scientists will have the opportunity to travel to international conferences such as those held by the Society for Neuroscience, BIOMAG, BrainModes, and the Organization for Human Brain Mapping to disseminate information.

### **How were the results disseminated to communities of interest?**

Our first paper has been published in *Frontiers in Human Neuroscience*, an open access journal. All communities interested in tinnitus will have access to the article. We are planning to submit MEGI and MRSI manuscripts by the spring 2016. In the coming year, as we present results from our project, scientists will have the opportunity to travel to international conferences to disseminate information.

### **What do you plan to do during the next reporting period to accomplish the goals?**

Our plans for the next reporting period include completing recruitment and imaging of tinnitus and control subjects using the following imaging modalities – 3T fMRI, MEGI, 7T fMRI, and 7T structural MRI. We will complete analysis of the MEGI and MRSI data for manuscript submissions in year 3.

## **4. IMPACT:**

**What was the impact on the development of the principal discipline(s) of the project?**

Our scientific findings are consistent with the striatal gating hypothesis for chronic tinnitus. This has potential impact for the development of an objective biomarker for tinnitus.

**What was the impact on other disciplines?**

These findings have potential impact on other phantom disorders, such as phantom limb pain.

**What was the impact on technology transfer?**

There is potential that our protocol using resting-state fMRI could become an objective diagnostic tool for assessment and monitoring of tinnitus, and other phantom disorders.

**What was the impact on society beyond science and technology?**

The striatal gating hypothesis has profound implications on the very essence of conscious experience. If further validated, it has potential to revolutionize our concept of external and internal perceptual realities.

## **5. CHANGES/PROBLEMS:**

**Changes in approach and reasons for change:**

Nothing to report.

**Actual or anticipated problems or delays and actions or plans to resolve them:**

Recruitment of Veterans proved challenging. We encountered a surprisingly high frequency of Veterans with disqualifying factors: moderate or more severe PTSD, metal in the head, and cardiac stents (7T fMRI and 7T MR spectroscopic imaging contraindicated). Resolution of subject recruitment delay has been addressed by reorienting efforts to capture tinnitus patients from UCSF Audiology, Bay Area Kaiser Permanente, and private practice clinics. This new effort will enable us to complete recruitment targets in year 3.

**Changes that had a significant impact on expenditures:**

Nothing to report.

**Significant changes in use or care of human subjects, vertebrate animals, biohazards, and/or select agents:**

Nothing to report.

**Significant changes in use or care of human subjects**

Nothing to report.

**Significant changes in use or care of vertebrate animals**

Nothing to report.

**Significant changes in use of biohazards and/or select agents**

Nothing to report.

**6. PRODUCTS:**

**Publications, conference papers, and presentations**

Hinkley LB, Mizuiri D, Hong OS, Nagarajan SS, and Cheung SW (2015) Increased striatal functional connectivity with auditory cortex in tinnitus. *Front Hum Neurosci* 9:568. doi:10.3389/fnhum.2015.00568.

## 7. PARTICIPANTS & OTHER COLLABORATING ORGANIZATIONS

### What individuals have worked on the project?

Name:	Steven W. Cheung
Project Role:	PI
Researcher Identifier (e.g. ORCID ID):	
Nearest person month worked:	1.74
Contribution to Project:	Dr. Cheung supervises all aspects of the study. He is actively engaged in audiological and imaging activities associated with this project. Dr. Cheung will jointly analyze data and prepare manuscripts with the research team. Dr. Cheung co-discovered area LC, the dorsal striatal structure hypothesized to be important in tinnitus awareness.

Name:	Srikantan S. Nagarajan
Project Role:	Co-PI
Researcher Identifier (e.g. ORCID ID):	
Nearest person month worked:	1.98
Contribution to Project:	Dr. Nagarajan supervises training of postdoctoral fellows to analyze resting-state MEGI, fMRI and MRSI data. Dr. Nagarajan is Director of the UCSF Biomagnetic Laboratory and is very experienced in functional connectivity imaging studies in humans.

Name:	Caroline Racine Belkoura
Project Role:	Co-Investigator
Researcher Identifier (e.g. ORCID ID):	
Nearest person month worked:	1.20
Contribution to Project:	Dr. Belkoura characterizes subjects neuropsychologically. She is an experienced neuropsychologist with specific expertise in performing neurocognitive evaluations. Dr. Racine performs, scores, analyzes, and interprets all neuropsychological tests.

Name:	Carly Demopoulos
Project Role:	Postdoctoral Fellow
Researcher Identifier (e.g. ORCID ID):	
Nearest person month worked:	6.0
Contribution to Project:	Dr. Demopoulos is a postdoctoral fellow and a certified neuropsychologist who is involved in screening and behavioral assessment of all study subjects. She leads the analysis of resting-state MEGI.

Name:	Leighton B. Hinkley
Project Role:	Postdoctoral Fellow
Researcher Identifier (e.g. ORCID ID):	
Nearest person month worked:	6.0
Contribution to Project:	Dr. Hinkley is a postdoctoral fellow. He leads the analysis of resting-state fMRI.

Name:	Danielle Mizuiri
Project Role:	Study Coordinator
Researcher Identifier (e.g. ORCID ID):	
Nearest person month worked:	6.0
Contribution to Project:	IRB management, subject recruitment, and imaging data collection (MRI and MEGI).

Name:	Coleman Garrett
Project Role:	Study Coordinator
Researcher Identifier (e.g. ORCID ID):	
Nearest person month worked:	6.0
Contribution to Project:	Along with Ms. Mizuiri, Mr. Garret is engaged in IRB management, subject recruitment, and imaging data collection (MRI and MEGI).

**Has there been a change in the active other support of the PD/PI(s) or senior/key personnel since the last reporting period?**

Nothing to report.

**What other organizations were involved as partners?**

Nothing to report.

## **8. SPECIAL REPORTING REQUIREMENTS:**

Not applicable.

## **9. APPENDICES:**

Copy of attached article by Hinkley LB, Mizuiri D, Hong OS, Nagarajan SS, and Cheung SW (2015) Increased striatal functional connectivity with auditory cortex in tinnitus. Front Hum Neurosci 9:568. doi:10.3389/fnhum.2015.00568.



# Increased striatal functional connectivity with auditory cortex in tinnitus

Leighton B. Hinkley<sup>1</sup>, Danielle Mizuiri<sup>1</sup>, OiSaeng Hong<sup>2</sup>, Srikantan S. Nagarajan<sup>1,3\*</sup> and Steven W. Cheung<sup>3,4\*</sup>

<sup>1</sup> Department of Radiology and Biomedical Imaging, University of California at San Francisco, San Francisco, CA, USA,

<sup>2</sup> Department of Community Health Systems, School of Nursing, University of California at San Francisco, San Francisco, CA, USA, <sup>3</sup> Department of Otolaryngology-Head and Neck Surgery, University of California at San Francisco, San Francisco, CA, USA, <sup>4</sup> Surgical Services, San Francisco Veterans Affairs Medical Center, San Francisco, CA, USA

## OPEN ACCESS

### Edited by:

John J. Foxe,  
Albert Einstein College of Medicine,  
USA

### Reviewed by:

Nathan Weisz,  
University of Trento, Italy  
Berthold Langguth,  
University of Regensburg, Germany  
Agnès Job,  
IRBA-Biomedical Research Institute  
of the Army, France

### \*Correspondence:

Steven W. Cheung  
steven.cheung@ucsf.edu;  
Srikantan S. Nagarajan  
sri@ucsf.edu

Received: 08 April 2015

Accepted: 28 September 2015

Published: 28 October 2015

### Citation:

Hinkley LB, Mizuiri D, Hong O, Nagarajan SS and Cheung SW (2015) Increased striatal functional connectivity with auditory cortex in tinnitus. *Front. Hum. Neurosci.* 9:568.  
doi: 10.3389/fnhum.2015.00568

Tinnitus is a common auditory perceptual disorder whose neural substrates are under intense debate. One physiologically based model posits the dorsal striatum to play a key role in gating auditory phantoms to perceptual awareness. Here, we directly test this model along with the roles of auditory and auditory-limbic networks in tinnitus non-invasively by comparing resting-state fMRI functional connectivity patterns in chronic tinnitus patients against matched control subjects without hearing loss. We assess resting-state functional connectivity of the caudate dorsal striatum (area LC), caudate head (CH), nucleus accumbens (NA), and primary auditory cortex (A1) to determine patterns of abnormal connectivity. In chronic tinnitus, increases in ipsilateral striatal-auditory cortical connectivity are found consistently only in area LC. Other patterns of increased connectivity are as follows: (1) right striatal area LC, A1, CH, and NA with parietal cortex, (2) left and right CHs with dorsal pre-frontal cortex, (3) NA and A1 with cerebellum, hippocampus, visual and ventral pre-frontal cortex. Those findings provide further support for a striatal gating model of tinnitus, where dysfunctionally permissive area LC enables auditory phantoms to reach perceptual awareness.

**Keywords:** resting-state fMRI, tinnitus, striatum, auditory cortex, functional connectivity

## INTRODUCTION

Tinnitus is a common perceptual disorder of auditory phantoms where peripheral audiometric hearing loss (HL) profiles alone cannot help clinicians to distinguish between patients who merely experience tinnitus from those who suffer from tinnitus (Coles, 1984; Tsai et al., 2012). Central auditory system hypotheses of tinnitus genesis have been proposed to account for the discrepancy between audiometric profiles and tinnitus perceptual attributes, including lemniscal system hyperactivity (Chen and Jastreboff, 1995; Norena and Eggermont, 2003; Kaltenbach, 2006), tonotopic map plasticity (Komiya and Eggermont, 2000; Syka, 2002; Roberts et al., 2010) and thalamocortical dysrhythmia (Llinas et al., 1999; Weisz et al., 2007) in frequencies including gamma (van der Loo et al., 2009; De Ridder et al., 2011). While those oscillatory (Sedley et al., 2012) and network (Husain, 2007) state models may ultimately prove to be requisite neurophysiological substrates underlying tinnitus, they do not address mechanisms of tinnitus awareness.

A recent development is the striatal gating model (Larson and Cheung, 2012), which hypothesizes the caudate nucleus to act as a gating mechanism for tinnitus awareness.

The striatal gating model is physiologically based, motivated by electrical stimulation experiments in dorsal striatal area LC, located at the junction of the head and body of the caudate nucleus, on awake and interactive humans. Direct stimulation of area LC during deep brain stimulation (DBS) surgery in movement disorders patients with comorbid chronic tinnitus modulates auditory phantom loudness (Cheung and Larson, 2010) and triggers auditory phantom percepts in HL patients without tinnitus (Larson and Cheung, 2012). Furthermore, vascular infarction of area LC results in enduring tinnitus loudness suppression (Larson and Cheung, 2013). According to this model, dysfunctional corticostriatal connections between the dorsal striatum and auditory cortex act as a pathway for auditory phantom representations to reach perceptual awareness. The normally restrictive dorsal striatum becomes pathologically permissive in chronic tinnitus. Although the physiological mechanisms are not clear, it has been proposed that alteration in the balance of excitation and inhibition either within the caudate or in its connections to auditory cortex modulates this permissiveness (Calabresi et al., 2000; Gouvard et al., 2011). The striatal gating model is complementary to other central nervous system hypotheses, including those that posit tinnitus is primarily an expectation mismatch within the auditory system (primary auditory cortex (A1); Eggermont and Roberts, 2004; Roberts et al., 2013) or is driven by abnormal auditory-limbic interactions [i.e., nucleus accumbens (NA); Leaver et al., 2011; Seydel-Greenwald et al., 2012]. While invasive direct electrical stimulation studies of the dorsal striatum in movement disorder patients with comorbid tinnitus provide support for a causal role of the basal ganglia in auditory phantom perception, to date no non-invasive neuroimaging study has directly tested the physiologically based striatal gating model in the more common

subpopulation of chronic tinnitus patients without movement disorder.

Here, we test the tinnitus striatal gating model directly using seeded coherence of resting-state fMRI on a cohort of chronic, constant tinnitus patients accounted for HL and a cohort of matched control individuals without tinnitus and without HL. Prior non-invasive studies of neuroanatomical connectivity and task-induced activation in the brain have provided evidence for alterations in neural structure and function in tinnitus, but only a handful have examined coherent activity in the brain at resting-state using EEG or fMRI (Vanneste et al., 2011; Kim et al., 2012; Maudoux et al., 2012a,b; Schmidt et al., 2013; Chen et al., 2014, 2015; Davies et al., 2014; Husain and Schmidt, 2014; Vanneste and De Ridder, 2015). None have directly assessed what roles striatal sub-divisions may play in auditory phantom perception. If area LC plays a prominent role in blocking phantom percepts and this mechanism breaks down in tinnitus, then alterations in resting-state functional connectivity should be observed between this structure and auditory cortical fields. Changes in resting-state connectivity for dorsal striatal area LC should be functionally distinct from other striatal sub-divisions and cortical structures involved in auditory perception. We hypothesize that in chronic tinnitus, abnormal functional connectivity between area LC and auditory cortices will be distinct from neighboring fields in the striatum.

## MATERIALS AND METHODS

### Participants

Fifteen patients (**Table 1**) with chronic, constant tinnitus (TIN) aged 30–63 years ( $M_{age} = 53.5$  years,  $SD = 13$ ; 3 females) were

**TABLE 1 | Demographic descriptions of subjects with chronic tinnitus.**

Audiometric data										
SID	Age	Gender	Handed	Left low	Left high	Right low	Right high	Rating	Tinnitus localization	THI
TIN 001	45	Male	Right	28	80	30	80	5	Right and left ears	78
TIN 002	40	Male	Right	10	21	3	23	1	Right and left ears	48
TIN 003	41	Female	Right	48	52	20	8	3	Left ear	14
TIN 004	29	Male	Right	5	8	48	48	3	Right ear	34
TIN 005	63	Male	Right	18	27	22	40	2	Right and left ears	18
TIN 006	69	Male	Right	40	68	30	67	4	Right and left ears	36
TIN 007	45	Female	Right	10	38	3	60	4	Right ear	35
TIN 008	40	Female	Right	22	12	73	50	5	Right ear	36
TIN 009	66	Male	Right	28	83	20	72	5	Right and left ears	52
TIN 010	67	Male	Right	38	60	28	60	4	Right and left ears	32
TIN 011	69	Male	Right	27	50	25	45	3	Right and left ears	44
TIN 012	55	Male	Right	8	20	8	23	1	Right and left ears	86
TIN 013	52	Male	Right	7	40	7	30	2	Left ear	22
TIN 014	63	Male	Right	12	42	12	37	3	Right and left ears	12
TIN 015	37	Male	Right	67	72	8	12	5	Left ear	38

Descriptors include age, gender, handedness, hearing profiles in the low and high frequency bands for the left and right ears, HL rating of the poorer frequency band and ear, location of tinnitus, and Tinnitus Handicap Inventory (THI) scores. HL rating (Rating): 1, normal to slight; 2, mild; 3, moderate loss; 4, moderately severe loss; 5, severe loss; 6, profound loss.

recruited from Otolaryngology and Audiology clinics affiliated with the University of California, San Francisco (UCSF). All patients underwent standard clinical audiometry to measure pure tone thresholds and completed the Tinnitus Handicap Inventory (THI; Newman et al., 1996) to assess tinnitus severity. Pure tone audiometric thresholds for low (0.5, 1.0, and 2.0 kHz) and high (4.0, 6.0, and 8.0 kHz) frequency bands were averaged separately to assess HL degree. HL rating was determined by the poorer ear, irrespective of frequency band. The Clark (1981) HL degree scale was adapted to construct the following rating measure: 1 ( $-10\text{--}25$  dB), 2 ( $26\text{--}40$  dB), 3 ( $41\text{--}55$ ), 4 ( $56\text{--}70$  dB), 5 ( $71\text{--}90$  dB), and 6 ( $90+$  dB). This metric was used as a covariate in subsequent analysis to account for variability in HL levels within the chronic tinnitus cohort. In addition, 15 healthy control (CON) participants without tinnitus or HL (HL = 1) were recruited from the greater San Francisco Bay Area, matched for age ( $M_{\text{age}}=57$  years,  $SD = 12$ ) and gender, but not for HL. All participants gave written informed consent following explanation of study procedures that were approved by the UCSF Committee on Human Research. All experiments were conducted in accordance with the Declaration of Helsinki.

## MRI Acquisition

MRI data was acquired using a 3.0T Siemens Trio (Siemens, Erlangen, Germany) at the UCSF Neuroscience Imaging Center (NIC). For each subject, a high-resolution anatomical MRI was acquired (MPRAGE; 160 1 mm slices, FOV = 256 mm, TR = 2300 ms, TE = 2.98 ms). Eight minutes (240 repetitions) of spontaneous fMRI data was collected (supine position, eyes closed) with a gradient echo-planar imaging (EPI) sequence (38 3.0 mm  $\times$  3.0 mm  $\times$  3.0 mm slides, TR = 2000 ms, TE = 28 ms).

## Data Preprocessing

Resting-state fMRI data was spatially pre-processed and EPI images were spatially realigned to a mean image and coregistered with the T1 image for each individual subject using SPM8<sup>1</sup>. All T1 images were segmented into gray and white matter images and spatially normalized to the MNI template (3 mm isotropic voxels) using the DARTEL toolbox in SPM8 (Ashburner, 2007). Combined transformations to the MNI template were then applied to each realigned EPI image, and those images were subsequently smoothed using a Gaussian kernel with an 8 mm full width at half maximum. After normalization of the EPI images, data from all voxels were linearly detrended and bandpass filtered (second-order Butterworth; 0.01–0.08 Hz) to minimize the effect of physiological artifacts on the resting-state signal. Subsequent functional connectivity analyses were confined to a mask of gray matter voxels from the segmented MNI template using custom-built tools.

## Seed Definition

Seed regions were generated using the MarsBar Matlab toolbox<sup>2</sup>. A 5 mm radius sphere was centered on a region of interest (ROI) in each subject's spatially preprocessed data. Seeds were

placed bilaterally in four ROIs: (1) area LC (LC), (2) caudate head (CH), (3) nucleus accumbens (NA), and (4) primary auditory cortex (A1), resulting in a total of eight seed ROIs. Seeds for LC and CH were anatomically defined individually by centering the seed over the region based on that subject's anatomical T1-weighted MRI. The NA seeds were chosen from the anatomical location of the accumbens from the Wake Forest University (WFU) PickAtlas toolbox<sup>3</sup> with the 5 mm sphere placed at the center of that location for every subject. For a particular A1 seed, a mask of the transverse temporal gyrus (TTG) was generated using the WFU PickAtlas. The seed region defined the center of mass. Functional connectivity estimates with the rest of the brain were computed separately for left and right seed ROIs.

## Functional Connectivity Analysis and Group Statistics

Functional connectivity between each ROI and the rest of the brain was computed using magnitude coherence (Coh) at low-frequency (<0.08Hz) oscillations of the BOLD signal. Magnitude coherence is a metric that estimates correlation in the frequency domain (see Brillinger, 2001; Muller et al., 2001; Sun et al., 2004; Hinkley et al., 2013). Following spatial and temporal preprocessing of EPI images, coherence estimates were calculated between the time series for each voxel in the seed with all remaining voxels in the brain, producing a single whole-brain coherence map for each seed voxel. Coherence values between each seed voxel with all other voxels in the brain were then Fisher Z-transformed and averaged across all seed voxels to yield a functional connectivity map for that ROI with all other regions in the brain (Figure 1). In order to normalize data for between group comparisons, each subject's functional connectivity map was standardized by taking the Fisher Z-transformed average score for each voxel and computing a Z-score across all voxels transformed prior to within-group averaging as well as across-group second-level statistics. Voxelwise comparisons between groups (TIN vs. CON) were performed using analysis of covariance (ANCOVA) with group as a factor, with HL magnitude as a covariate. Corrections for multiple comparisons were performed using a cluster thresholding statistic on the ANCOVA results ( $p < 0.0075$ ,  $k = 12$  contiguous voxels).

## RESULTS

### Connectivity Patterns in Controls

Seed connectivity patterns of those ROIs in control subjects provide reference information for comparisons. Figure 1 shows significant resting-state functional connectivity patterns of the four ROIs (LC, CH, NA, and A1) in control subjects. Although unique connectivity patterns are evident for each seed, there is considerable overlap for area LC and CH. Left and right LC (Figures 1A,B): connections to dorsomedial prefrontal cortex

<sup>1</sup><http://www.fil.ion.ucl.ac.uk/spm/software/spm8/>

<sup>2</sup><http://marsbar.sourceforge.net>

<sup>3</sup>[fmri.wfubmc.edu/software/PickAtlas](http://fmri.wfubmc.edu/software/PickAtlas)

(dmPFC) and the insula, and basal ganglia bilaterally. Medial and lateral variations in LC seed locations yield similar patterns of functional connectivity. Left and right CH (**Figures 1C,D**): also shows connections with dmPFC bilaterally and regions of the insula and neighboring structures of the basal ganglia. Left and right NA (**Figures 1E,F**) in the ventral striatum: connections with vmPFC, cerebellum, superior temporal lobe and posterior cingulate cortex bilaterally (lower middle rows). Left and right A1 (**Figures 1G,H**): connections to each other, cerebellum, medial

prefrontal structures, including dmPFC and the supplementary motor area (SMA), as well as the cuneus in the occipital lobe.

### Tinnitus vs. Control Analyses: Subcortical Seeds

For left and right area LC, there are statistically significant increases in connectivity to the ipsilateral medial temporal gyrus (MTG) and superior temporal gyrus (STG) in the tinnitus



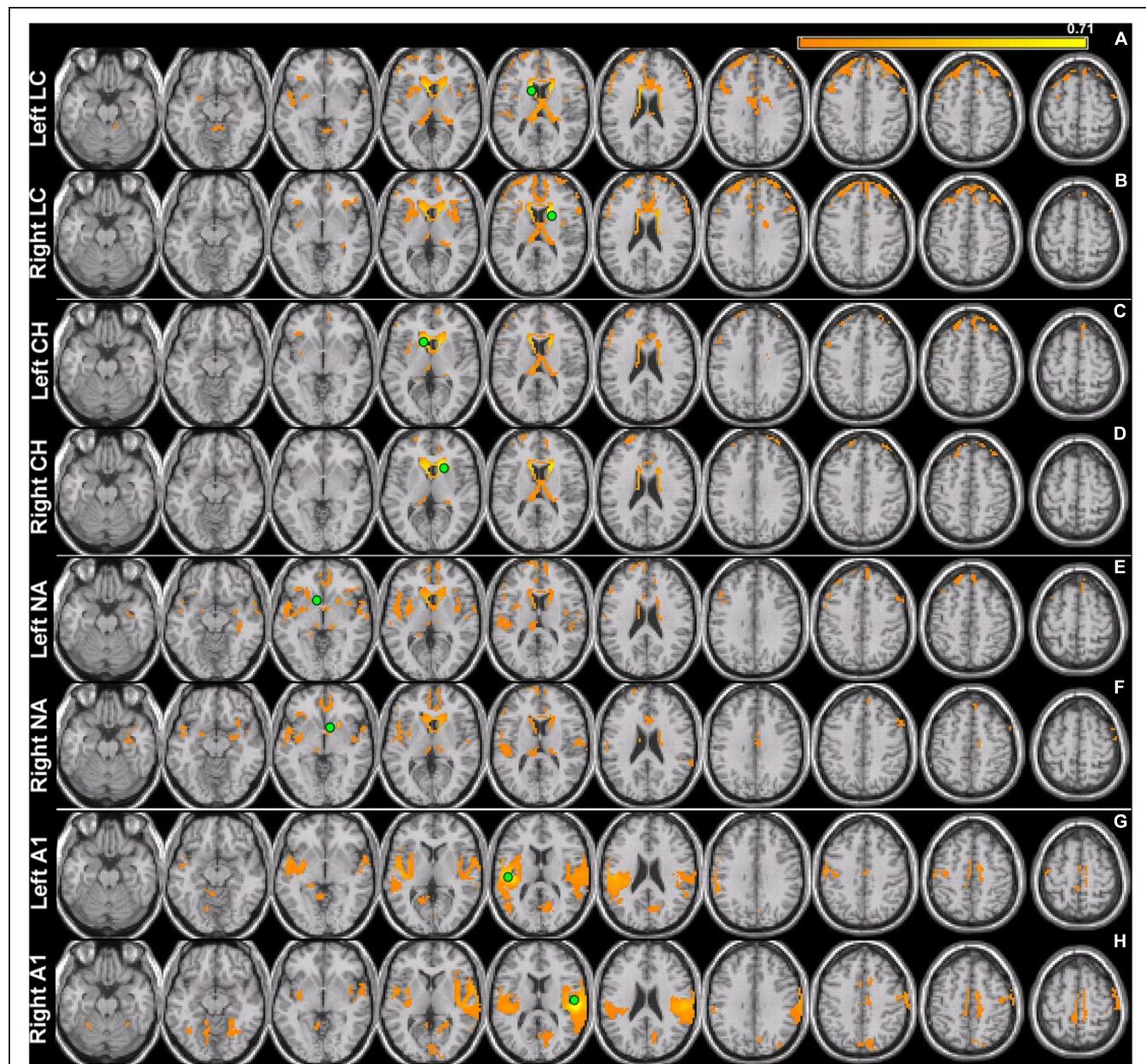

**FIGURE 1 | Seed connectivity patterns in control subjects.** Seeds (green) are placed in the left and right hemispheres of area LC (LC), caudate head (CH), nucleus accumbens (NA), and primary auditory cortex (A1). Within-subject group averages in the control cohort for the eight seeds that are used to identify resting-state networks show unique connectivity patterns (**A–H**) for each pair. Significant functionally connected voxels include those underneath the marked seed (green circle). All maps are thresholded (80% maximum coherence value) and superimposed on horizontal slices (left-to-right,  $z = -22, -12, -2, 5, 15, 25, 32, 42, 52, 62$ ) of a template brain using MRIcro (<http://www.mccauslandcenter.sc.edu/mricro/>).



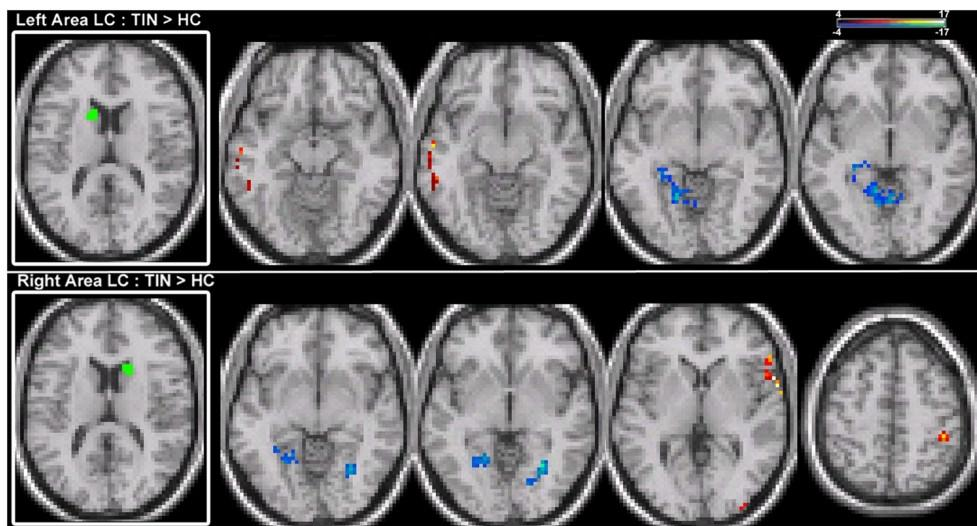

**FIGURE 2 | Comparison of tinnitus vs. control: area LC seeds.** ANCOVA with hearing loss (HL) as a covariate (thresholded at 0.0075,  $k = 12$ ). **(Top)** Left LC chronic tinnitus resting-state connectivity is increased (red) with auditory regions of the middle temporal gyrus (MTG) and decreased (blue) with lingual gyrus and cerebellum (left-to-right,  $z = -14, -13, -8, -6$ ). **(Bottom)** Right LC chronic tinnitus resting-state connectivity is increased with auditory regions of the superior temporal gyrus (STG), middle occipital gyrus (MOG), and post-central gyrus (PoCG) and decreased with the lingual gyrus (left-to-right,  $z = -5, -2, 2, 52$ ). All coordinates are in MNI space and functional overlays (color bar =  $F$ -value) performed using MRICro.

cohort (**Figure 2; Table 2**). This increased functional connectivity is still significant after accounting for HL in the poorer ear (**Table 1**). Therefore, connectivity strength of area LC with auditory cortex is abnormally increased in chronic tinnitus. This relationship supports the hypothesis that striatal dysfunction in tinnitus may be the conduit for passage of auditory phantoms that reside in the central auditory system into perceptual awareness. Beyond increased auditory corticostriatal coherence, increased connections are also present between right area LC and the middle occipital gyrus (MOG) and post-central gyrus (PoCG; **Figure 2; Table 2**). Decreases in resting-state functional connectivity are identified in connections between both left and right LC and the lingual gyrus and left LC with the cerebellum (**Figure 2; Table 2**).

Increases in resting-state coherence with the auditory system are not observed for the CH. Increased connections in the tinnitus cohort are observed for the left and right CH with dorsal pre-frontal cortex in the middle frontal gyrus (MFG) and superior frontal gyrus (SFG) and the right inferior parietal lobe (IPL; **Figure 3; Table 2**). Increased connections are also observed for left CH with the contralateral putamen and cingulate cortex (**Figure 3; Table 2**). Decreased connections in the tinnitus cohort are observed between right CH with the cerebellum and lingual gyrus (**Figure 3; Table 2**).

For connections of the NA, increased connectivity is observed between the right NA and left MTG, but not for the left NA (**Figure 4; Table 2**). Both regions show increased connectivity with the left IPL (**Figure 4; Table 2**). For left NA, decreased connections are observed with the right STG, cerebellum, and lingual gyrus (**Figure 4; Table 2**). For right NA, additional increased connections include left ventral

SFG in orbitofrontal cortex, cerebellum, and lingual gyrus (**Figure 4; Table 2**). No decreased connections are detected for right NA.

### Tinnitus vs. Control Analyses: Cortical Seeds

Seeds placed in left and right A1 exhibit alterations in resting-state functional connectivity. Increases in connectivity are observed between both seeds and left orbital pre-frontal cortex in the SFG and MTG (**Figure 5; Table 2**). Furthermore, there are increased connections between left A1 and the anterior STG, cerebellum, right parahippocampal gyrus (PHCG) and lingual gyrus. For right A1, increased connections are also identified with the right MOG and PoCG (**Figure 5; Table 2**). Collectively, the tinnitus cohort shows increased connectivity for both seeds between A1 and multiple networks encompassing orbital pre-frontal cortex, the PHCG, cerebellum, and visual cortex.

## DISCUSSION

In chronic tinnitus patients adjusted for HL and compared with matched controls, the notable functional connectivity map finding is increased coherence between area LC and ipsilateral auditory cortical fields of the MTG and STG. This consistent, increased coherence is specific to dorsal striatal area LC and is distinct from patterns of connectivity at other sub-divisions of the basal ganglia, including the ventral striatum. Among unique connections of area LC, connections between the basal ganglia and auditory cortex are only discernible in the network for area LC in patients with chronic tinnitus, indicating specificity in the underlying neurobiology of auditory phantom percepts.

**TABLE 2 |** Target region locations (labels for local maxima and x, y, z coordinates), p-value at the local maxima and cluster size (in voxels) from a group comparison between patients with chronic tinnitus and matched controls, with hearing loss level as a covariate.

Seed region	Targets : left hemisphere seed	p	Targets: right hemisphere seed	p	Target network
Area LC	↑ Left MTG (-58, -12, -13) ↓ Left lingual gyrus (-17, -59, -8) ↓ Left culmen (-14, -49, -6)	0.00740 0.00590 0.00660	↑ Right STG (62, 82) ↓ Left lingual gyrus (-11, -58, -2) ↓ Right lingual gyrus (23, -63, -5) ↑ Right MOG (36, -95, 5) ↑ Right PoCG (44, -39, 52)	0.00046 0.00450 0.00044 0.00680 0.00210	Auditory Visual  Cerebellar Parietal
Caudate Head	↑ Right putamen (20, 7, -11) ↑ Right MFG (3, 45, 47) ↑ Right cingulate (5, 17, 47) ↑ Right IPL (41, -40, 53)	0.00126 0.00240 0.00520 0.00076	↓ Left culmen (-8, -59, -6) ↓ Right lingual gyrus (24, -65, -8) ↑ Left SFG (-3, 38, 54) ↑ Right IPL (42, -38, 51)	0.00360 0.00740 0.00720 0.00110	Cerebellar Basal Ganglia Visual Dorsal Pre-frontal Default mode network (DMN) Parietal
Nucleus Accumbens	↓ Right STG (65, -24, -1) ↓ Right culmen (10, -55, 6) ↓ Left lingual gyrus (-16, -55, 7) ↓ Right lingual gyrus (19, -69, 6) ↓ Left IPL (-36, -44, 48)	0.00600 0.00079 0.00220 0.00130 0.00630	↑ Left MTG (-60, -26, -12) ↑ Left SFG (-4, 52, -21) ↑ LeftPoCb (-12, -76, -23) ↑ Left lingual (-25, -76, -12) ↑ Left IPL (-40, -38, 48)	0.00650 0.00210 0.00400 0.00120 0.00420	Auditory Orbital pre-frontal Cerebellar Visual Parietal
Primary Auditory Cortex	↑ Right anterior STG (52, 14, -25) ↑ Left MTG (-65, -34, -6) ↑ Left SFG (-6, 56, -21) ↑ Left PoCb (-11, -79, -21) ↑ Right PHCG (27, 3, -13) ↑ Left lingual gyrus (-29, -82, -11)	0.00740 0.00730 0.00210 0.00650 0.00210 0.00330	↑ Left MTG (-60, -34, -7) ↑ Left SFG (-6, 55, -21) ↑ Right MOG (50, -70, -12) ↑ Right PoCG (64, -24, 18)	0.00740 0.00230 0.00710 0.00730	Temporal pole Auditory Orbital pre-frontal Cerebellar Hippocampal Visual Parietal

Target regions for the four different seed regions (area LC, CH, NA, and A1) are shown for each hemisphere. Target regions are organized by the target network shown in the last column. SFG, superior frontal gyrus; IPL, inferior parietal lobe; MTG, middle temporal gyrus; MOG, middle occipital gyrus; PoCG, post-central gyrus; STG, superior temporal gyrus; MFG, middle frontal gyrus; PHCG, parahippocampal gyrus; PoCb, posterior cerebellum.

Those findings provide further support for a basal ganglia-centric model and a potential platform to measure tinnitus objectively.

Increased connectivity of area LC with ipsilateral auditory cortex in chronic tinnitus may be altered by lesioning the dorsal striatum, where vascular insult to area LC causes tinnitus suppression to be more robustly expressed in the ipsilateral ear (Larson and Cheung, 2013). Whereas the dorsal striatum plays an important role in gating auditory phantom representations in auditory cortex for perceptual awareness, functional subdivisions of the basal ganglia may play separate, but undefined roles in chronic tinnitus. Hyperconnectivity of area LC may be acting as a low-resistance conduit through which auditory phantoms represented in the central auditory system are gated into perceptual awareness. It should be noted that group differences in the connections of area LC to the MTG/STG remain significant following adjustment for HL. ANCOVA results account for HL magnitude by treating it as a covariate in the group analysis. This finding is congruent with the clinical observation that tinnitus severity as assessed by the THI is

uncorrelated with the absolute and relative magnitude of HL in the poorer ear (Tsai et al., 2012).

Beyond abnormal basal ganglia connectivity, chronic tinnitus patients also have abnormal patterns of auditory cortical connectivity. A1 has increased coherence with the PHCG, cerebellum, and orbital pre-frontal cortex, a major hub of the default mode network (DMN; Greicius et al., 2003). While not directly related to the striatal gating model, it is possible that increased connectivity between A1 and subregions of the DMN (as well as CH with the DMN) may be related to introspection in this cohort, a function known to be modulated by the DMN (Fransson, 2005). Previous studies have shown that the strength of regional functional connectivity (global cross-correlations of the BOLD signal) for regions of the DMN are related to the amplitude of auditory phantom percepts (Ueyama et al., 2013), though this relationship between A1 and the DMN is not replicated in the current study.

Neuroanatomical tracer studies of connections between the striatum with surrounding cortical fields in the temporal lobe



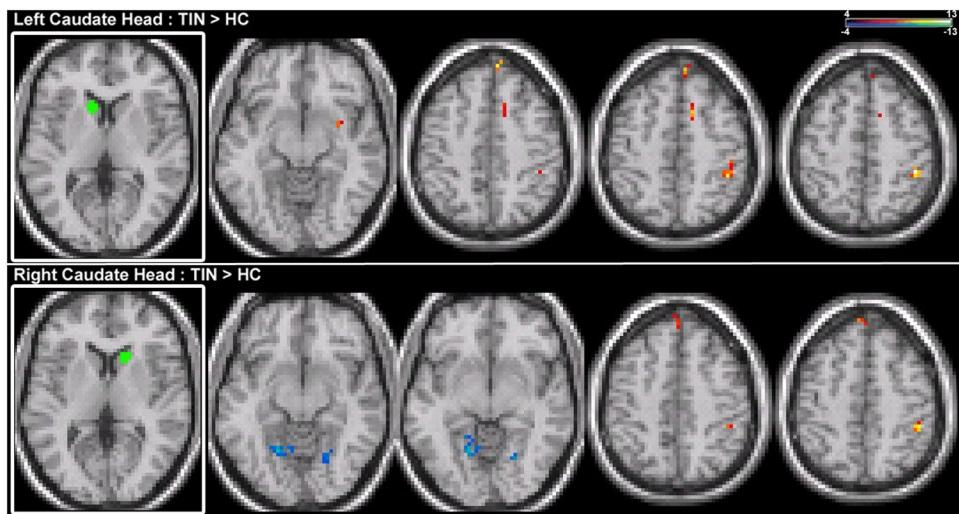

**FIGURE 3 | Comparison of tinnitus vs. control: CH seeds.** **(Top)** Left CH chronic tinnitus resting-state connectivity is increased with the putamen, middle frontal gyrus (MFG), cingulate, and inferior parietal lobe (IPL) of the right hemisphere (left-to-right,  $z = -11, 46, 48, 53$ ). **(Bottom)** Right CH chronic tinnitus resting-state connectivity is increased with the left dorsal superior frontal gyrus (SFG) and right IPL and decreased with the cerebellum and lingual gyrus (left-to-right,  $z = -8, -6, 51, 54$ ). Conventions as in **Figure 2**.



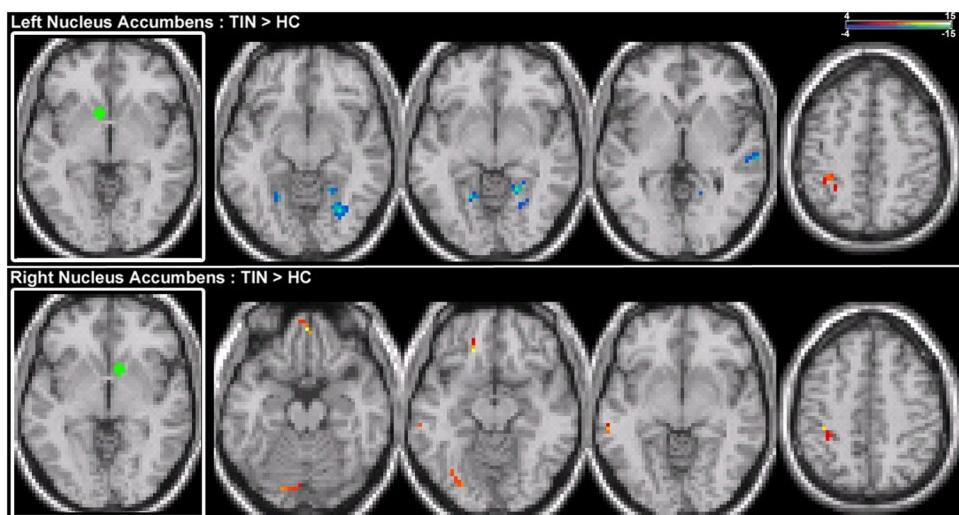

**FIGURE 4 | Comparison of tinnitus vs. control: NA seeds.** **(Top)** Left NA chronic tinnitus resting-state connectivity is increased with the left IPL and decreased with the right STG, cerebellum, and lingual gyrus (left-to-right,  $z = -11, -6, -2, 48$ ). **(Bottom)** Right NA chronic tinnitus resting-state connectivity is increased with the left MTG, ventral SFG, cerebellum, lingual gyrus, and IPL (left-to-right,  $z = -21, -12, -3, 48$ ). Conventions as in **Figure 2**.

are remarkable for dorsal striatal connectivity to auditory cortex outside A1 (Reale and Imig, 1983; Selemon and Goldman-Rakic, 1985; Parent and Hazrati, 1995; Yeterian and Pandya, 1998). Besides A1, rostral auditory belt fields connect directly to the caudate in marmoset monkeys (de la Mothe et al., 2006). Similar patterns of connections have been identified in humans using non-invasive neuroimaging studies (Postuma and Dagher, 2006; Robinson et al., 2012). It follows that requisite corticostriatal neural circuitry is in place for dysfunctional striatal connectivity to enable perception of auditory phantoms. Altered auditory corticostriatal connectivity may drive change to a phantom

percept network state where connectivity strengths of dense interconnections (Middleton and Strick, 2002) between the striatum and prefrontal cortical fields (dorsolateral, ventrolateral, medial, cingulate) are rebalanced. This notion is supported in the present study by our observations in the tinnitus cohort of increased connectivity with either medial pre-frontal, orbital pre-frontal, or cingulate cortex. However, the clinical correlates of those aberrant striatal–prefrontal connections in tinnitus remain to be defined. Voxelwise correlations with THI scores in the tinnitus cohort were insignificant when corrected for multiple comparisons. Future studies will need to investigate, in larger



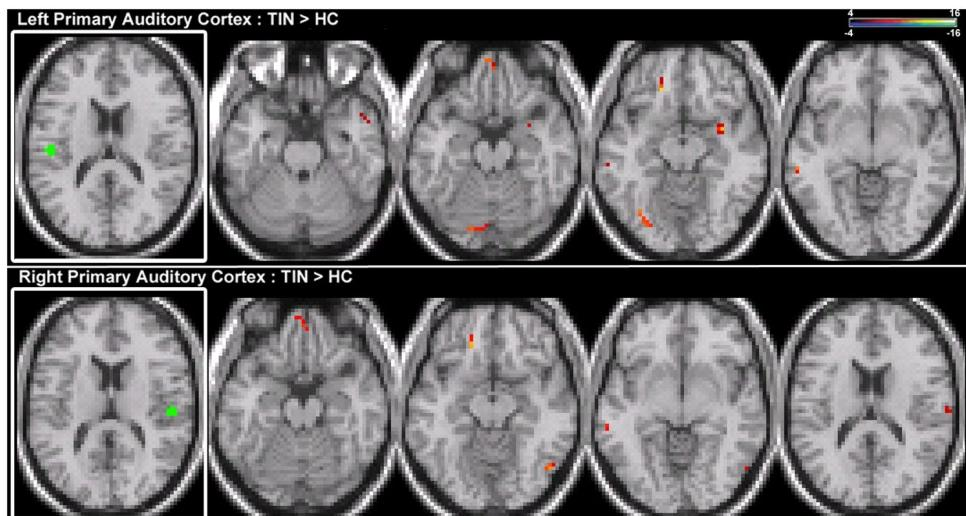

**FIGURE 5 | Comparison of tinnitus vs. control: primary auditory cortex seeds. (Top)** Left primary auditory cortex (A1) chronic tinnitus resting-state connectivity is increased with the anterior STG, MTG, ventral SFG, cerebellum, parahippocampal gyrus (PHCG), and lingual gyrus (left-to-right,  $z = -21, -13, -11, -6$ ). **(Bottom)** Right A1 chronic tinnitus resting-state connectivity is increased with the MTG, ventral SFG, MOG, and PoCG (left-to-right,  $z = -21, -18, -12, 17$ ). Conventions as in **Figure 2**.

cohorts, relationships between tinnitus variables (such as distress, loudness) with patterns of connectivity to isolate functional substrates of pathologic networks. Functional analysis can be complemented with anatomical measurements. For example, volumetric analysis shows reduced gray matter in vmPFC where the magnitude of reduction is correlated with tinnitus loudness (Leaver et al., 2012).

This first study to evaluate directly connectivity patterns of striatum sub-divisions in chronic tinnitus validates the striatal gating model and confirms findings of prior resting-state EEG and fMRI studies (Vanneste et al., 2011; Maudoux et al., 2012a,b). Increases in functional connectivity with the PHCG are also observed in EEG studies of tinnitus, particularly in responders to transcranial stimulation (Vanneste et al., 2011). Similar to the patterns of resting-state functional connectivity we observe here, coherent oscillations between auditory cortex and the posterior cingulate are related to tinnitus symptoms (Vanneste and De Ridder, 2015). Studies using Independent Component Analysis on resting-state fMRI data have identified increased, aberrant connectivity of regions including the PHCG and parietal lobe (Maudoux et al., 2012b; Schmidt et al., 2013) and basal ganglia, and NA and cerebellum (Maudoux et al., 2012a,b). Interestingly, a recent study inducing tinnitus pharmacologically (Chen et al., 2015) reports increased connections between auditory cortex and the cerebellum and hippocampal gyrus, in concordance with the present study. Our finding of reduced connectivity in the lingual gyrus is consistent with the observations of Lehner et al. (2014), where reduced gray matter volume correlates with improvement in symptoms following TMS. Increased connections between the auditory network and dmPFC were reported in a small sample of tinnitus patients on a resting-state fMRI study (Kim et al., 2012), but other studies have failed to reproduce this finding

(Schmidt et al., 2013; Davies et al., 2014). Heterogeneity among tinnitus cohorts may be contributing to network state variations.

There are several limitations to this study. Our sample size of 15 subjects in the chronic tinnitus cohort is relatively small. While our tinnitus and control cohorts are well matched for gender, age, and handedness, they are not matched for HL. HL is inhomogeneous in the poorer ear (**Table 1**). Tinnitus laterality is bilateral in 8 and unilateral in 7. This study is not sufficiently powered to ascertain whether tinnitus laterality is associated with distinct patterns of corticostriatal connectivity. Despite this heterogeneity, robust group differences manifest as increases in unilateral functional connectivity between area LC and auditory cortex in chronic tinnitus. Future studies on corticostriatal connectivity may address potential confounds by matching HL profiles of the tinnitus and control cohorts (as in Schmidt et al., 2013) or studying tinnitus patients with no HL at all (as in Chen et al., 2014). Larger cohorts can address the extent to which HL and tinnitus laterality impacts coherence in the BOLD signal between regions (Tibbetts et al., 2011; Schmidt et al., 2013), and reduce the likelihood of false positives. Although acquisition parameters in this study provide stability in the signal (Van Dijk et al., 2010) future studies examining longitudinal scale resting-state functional connectivity would require longer acquisition times (Birn et al., 2013). With those next steps, we can start to unravel how alterations in connectivity affect perceptual, attentional, and emotional aspects of tinnitus among subgroups.

In summary, the current work contributes to a growing body of literature examining corticostriatal interactions in tinnitus. A testable hypothesis of the striatal gating model of tinnitus has been assessed using resting-state fMRI. The physiologically

based model derived from awake, interactive humans reporting on tinnitus modulation from direct electrical stimulation of the caudate nucleus predicts abnormal connectivity between area LC and auditory cortex. Results from this study have taken a step forward to validate the striatal gating model.

## REFERENCES

- Ashburner, J. (2007). A fast diffeomorphic image registration algorithm. *Neuroimage* 38, 95–113. doi: 10.1016/j.neuroimage.2007.07.007
- Birn, R. M., Molloy, E. K., Patriat, R., Parker, T., Meier, T. B., Kirk, G. R., et al. (2013). The effect of scan length on the reliability of resting-state fMRI connectivity estimates. *Neuroimage* 83, 550–558. doi: 10.1016/j.neuroimage.2013.05.099
- Brillinger, D. R. (2001). *Time Series: Data Analysis and Theory*. Philadelphia, PA: Society for Industrial and Applied Mathematics.
- Calabresi, P., Centozzone, D., Gubellini, P., Marfia, G. A., Pisani, A., Sancesario, G., et al. (2000). Synaptic transmission in the striatum: from plasticity to neurodegeneration. *Prog. Neurobiol.* 61, 231–265. doi: 10.1016/S0301-0082(99)00030-1
- Chen, G. D., and Jastreboff, P. J. (1995). Salicylate-induced abnormal activity in the inferior colliculus of rats. *Hear. Res.* 82, 158–178. doi: 10.1016/0378-5955(94)00174-O
- Chen, Y. C., Li, X., Wang, J., Lu, C. Q., Yang, M., Jiao, Y., et al. (2015). Tinnitus and hyperacusis involve hyperactivity and enhanced connectivity in auditory-limbic-arousal-cerebellar network. *Elife* 12:e06576. doi: 10.7554/elife.06576
- Chen, Y. C., Zhang, J., Li, X. W., Xia, W., Feng, X., Gao, B., et al. (2014). Aberrant spontaneous brain activity in chronic tinnitus patients revealed by resting-state functional MRI. *Neuroimage Clin.* 6, 222–228. doi: 10.1016/j.nicl.2014.09.011
- Cheung, S. W., and Larson, P. S. (2010). Tinnitus modulation by deep brain stimulation in locus of caudate neurons (area LC). *Neuroscience* 169, 1768–1778. doi: 10.1016/j.neuroscience.2010.06.007
- Clark, J. G. (1981). Uses and abuses of hearing loss classification. *ASHA* 23, 493–500.
- Coles, R. R. A. (1984). Epidemiology of tinnitus: (2) Demographic and clinical features. *J. Laryngol. Otol.* 98, 195–202. doi: 10.1017/S17551463000466
- Davies, J., Gander, P. E., Andrews, M., and Hall, D. A. (2014). Auditory network connectivity in tinnitus patients: a resting-state fMRI study. *Int. J. Audiol.* 53, 192–198. doi: 10.3109/14992027.2013.846482
- de la Mothe, L. A., Blumell, S., Kajikawa, Y., and Hackett, T. A. (2006). Cortical connections of the auditory cortex in marmoset monkeys: core and medial belt regions. *J. Comp. Neurol.* 496, 27–71.
- De Ridder, D., van der Loo, E., Vanneste, S., Gais, S., Plazier, M., Kovacs, S., et al. (2011). Theta-gamma dysrhythmia and auditory phantom perception. *J. Neurosurg.* 114, 912–921. doi: 10.3171/2010.11.JNS10335
- Eggermont, J. J., and Roberts, L. E. (2004). The neuroscience of tinnitus. *Trends Neurosci.* 27, 676–682. doi: 10.1016/j.tins.2004.08.010
- Fransson, P. (2005). Spontaneous low-frequency BOLD signal fluctuations: an fMRI investigation of the resting-state default mode of brain function hypothesis. *Hum. Brain Mapp.* 26, 15–29. doi: 10.1002/hbm.20113
- Goubard, V., Fino, E., and Venance, L. (2011). Contribution of astrocytic glutamate and GABA uptake to corticostratial information processing. *J. Physiol.* 589, 2301–2319. doi: 10.1113/jphysiol.2010.203125
- Greicius, M. D., Krasnow, B., Reiss, A. L., and Menon, V. (2003). Functional connectivity in the resting brain: a network analysis of the default mode hypothesis. *Proc. Natl. Acad. Sci. U.S.A.* 100, 253–258. doi: 10.1073/pnas.0135058100
- Hinkley, L. B., Sekihara, K., Owen, J. P., Westlake, K. P., Byl, N. N., and Nagarajan, S. S. (2013). Complex-value coherence mapping reveals novel abnormal resting-state functional connectivity networks in task-specific focal hand dystonia. *Front. Neurol.* 4:149. doi: 10.3389/fneur.2013.00149
- Husain, F. T. (2007). Neural network models of tinnitus. *Prog. Brain Res.* 166, 125–140. doi: 10.1016/S0079-6123(07)66011-7
- Husain, F. T., and Schmidt, S. A. (2014). Using resting state functional connectivity to unravel networks of tinnitus. *Hear. Res.* 307, 153–162. doi: 10.1016/j.heares.2013.07.010
- Kaltenbach, J. A. (2006). The dorsal cochlear nucleus as a participant in the auditory, attentional and emotional components of tinnitus. *Hear. Res.* 21, 224–234. doi: 10.1016/j.heares.2006.01.002
- Kim, J. Y., Kim, Y. H., Lee, S., Seo, J. H., Song, H. J., Cho, J. H., et al. (2012). Alteration of functional connectivity in tinnitus brain revealed by resting-state fMRI? A pilot study. *Int. J. Audiol.* 51, 413–417. doi: 10.3109/14992027.2011.652677
- Komiya, H., and Eggermont, J. J. (2000). Spontaneous firing activity of cortical neurons in adult cats with reorganized tonotopic map following pure-tone trauma. *Acta Otolaryngol.* 120, 750–756. doi: 10.1080/00016480075000298
- Larson, P. S., and Cheung, S. W. (2012). Deep brain stimulation in area LC controllably triggers auditory phantom percepts. *Neurosurgery* 70, 398–406. doi: 10.1227/NEU.0b013e3182320ab5
- Larson, P. S., and Cheung, S. W. (2013). A stroke of silence: tinnitus suppression following placement of a deep brain simulation electrode with infarction in area LC. *J. Neurosurg.* 118, 192–194. doi: 10.3171/2012.9.JNS12594
- Leaver, A. M., Renier, L., Chevillet, M. A., Morgan, S., Kim, H. J., and Rauschecker, J. P. (2011). Dysregulation of limbic and auditory networks in tinnitus. *Neuron* 69, 33–43. doi: 10.1016/j.neuron.2010.12.002
- Leaver, A. M., Seydel-Greenwald, A., Turesky, T. K., Morgan, S., Kim, H. J., and Rauschecker, J. P. (2012). Cortico-limbic morphology separates tinnitus from tinnitus distress. *Front. Syst. Neurosci.* 6:21. doi: 10.3389/fnsys.2012.00021
- Lehner, A., Langguth, B., Poepll, T. B., Rupprecht, R., Hajak, G., Landgrebe, M., et al. (2014). Structural brain changes following left temporal low-frequency rTMS in patients with subjective tinnitus. *Neural Plasticity* 2014:132058.
- Llinás, R. R., Ribary, U., Jeanmonod, D., Kronberg, E., and Mitra, P. P. (1999). Thalamocortical dysrhythmia: a neurological and neuropsychiatric syndrome characterized by magnetoencephalography. *Proc. Natl. Acad. Sci. U.S.A.* 96, 15222–15227. doi: 10.1073/pnas.96.26.15222
- Maudoux, A., Lefebvre, P., Cabay, J. E., Demertzis, A., Vanhaudenhuyse, A., Laureys, S., et al. (2012a). Auditory resting-state network connectivity in tinnitus: a functional MRI study. *PLoS ONE* 7:e36222. doi: 10.1371/journal.pone.0036222
- Maudoux, A., Lefebvre, P., Cabay, J. E., Demertzis, A., Vanhaudenhuyse, A., Laureys, S., et al. (2012b). Connectivity graph analysis of the auditory resting state network in tinnitus. *Brain Res.* 1485, 10–21. doi: 10.1016/j.brainres.2012.05.006
- Middleton, F. A., and Strick, P. L. (2002). Basal-ganglia ‘projections’ to the prefrontal cortex of the primate. *Cereb. Cortex* 12, 926–935. doi: 10.1093/cercor/12.9.926
- Muller, K., Lohmann, G., Bosch, V., and von Cramon, D. Y. (2001). On multivariate spectral analysis of fMRI time series. *Neuroimage* 14, 347–356. doi: 10.1006/nimg.2001.0804
- Newman, C. W., Jacobson, G. P., and Spitzer, J. B. (1996). Development of the tinnitus handicap inventory. *Arch. Otolaryngol. Head Neck Surg.* 122, 143–148. doi: 10.1001/archotol.1996.01890140029007
- Norena, A. J., and Eggermont, J. J. (2003). Changes in spontaneous neural activity immediately after an acoustic trauma: implications for neural correlates of tinnitus. *Hear. Res.* 183, 137–153. doi: 10.1016/S0378-5955(03)00225-9
- Parent, A., and Hazrati, L. N. (1995). Functional anatomy of the basal ganglia. I. The cortico-basal ganglia-thalamo-cortical loop. *Brain Res. Rev.* 20, 91–127.
- Postuma, R. B., and Dagher, A. (2006). Basal ganglia functional connectivity based on a meta-analysis of 126 positron emission tomography and functional

## ACKNOWLEDGMENTS

This work was supported by the Department of Defense (Award W81XWH-13-1-0494 to SC), UCSF Academic Senate Committee (Individual Investigator Grant to SC), and Coleman Memorial and Hearing Research, Inc, endowment funds.

- magnetic resonance imaging publications. *Cereb. Cortex* 16, 1508–1521. doi: 10.1093/cercor/bhj088
- Reale, R. A., and Imig, T. J. (1983). Auditory cortical field projections to the basal ganglia of the cat. *Neuroscience* 8, 327–334. doi: 10.1016/0306-4522(83)90026-X
- Roberts, L. E., Eggermont, J. J., Caspary, D. M., Shore, S. E., Melcher, J. R., and Kaltenbach, J. A. (2010). Ringing ears: the neuroscience of tinnitus. *J. Neurosci.* 30, 14972–14979. doi: 10.1523/JNEUROSCI.4028-10.2010
- Roberts, L. E., Husain, F. T., and Eggermont, J. J. (2013). Role of attention in the generation and modulation of tinnitus. *Neurosci. Biobehav. Rev.* 37, 1754–1773. doi: 10.1016/j.neubiorev.2013.07.007
- Robinson, J. L., Laird, A. R., Glahn, D. C., Blangero, J., Sanghera, M. K., Pessoa, L., et al. (2012). The functional connectivity of the human caudate: an application of meta-analytic connectivity modeling with behavioral filtering. *Neuroimage* 60, 117–129. doi: 10.1016/j.neuroimage.2011.12.010
- Schmidt, S. A., Akrofi, K., Carpenter-Thompson, J. R., and Husain, F. T. (2013). Default mode, dorsal attention and auditory resting state networks exhibit differential functional connectivity in tinnitus and hearing loss. *PLoS ONE* 8:e76488. doi: 10.1371/journal.pone.0076488
- Sedley, W., Teki, S., Kumar, S., Barnes, G. R., Bamiou, D. E., and Griffiths, T. D. (2012). Single-subject oscillatory  $\gamma$  responses in tinnitus. *Brain* 135, 3089–3100. doi: 10.1093/brain/aws220
- Selemon, L. D., and Goldman-Rakic, P. S. (1985). Longitudinal topography and interdigitation of corticostriatal projections on the rhesus monkey. *J. Neurosci.* 5, 776–794.
- Seydel-Greenwald, A., Leaver, A. M., Turesky, T. K., Morgan, S., Kim, H. J., and Rauschecker, J. P. (2012). Functional MRI evidence for a role of ventral prefrontal cortex in tinnitus. *Brain Res.* 1485, 22–39. doi: 10.1016/j.brainres.2012.08.052
- Sun, F. T., Miller, L. M., and D'Esposito, M. (2004). Measuring interregional functional connectivity using coherence and partial coherence analyses of fMRI data. *Neuroimage* 21, 647–658. doi: 10.1016/j.neuroimage.2003.09.056
- Syka, J. (2002). Plastic changes in the central auditory system after hearing loss, restoration of function, and during learning. *Physiol. Rev.* 82, 601–636. doi: 10.1152/physrev.00002.2002
- Tibbatts, K., Ead, B., Umansky, A., Coalson, R., Schlaggar, B. L., Firszt, J. B., et al. (2011). Interregional brain interactions in children with unilateral hearing loss. *Otolaryngol. Head Neck Surg.* 144, 602–611. doi: 10.1177/0194599810394954
- Tsai, B. S., Sweetow, R. W., and Cheung, S. W. (2012). Audiometric asymmetry and tinnitus laterality. *Laryngoscope* 122, 1148–1153. doi: 10.1002/lary.23242
- Ueyama, T., Donishi, T., Ukai, S., Ikeda, Y., Hotomi, M., Yamanaka, N., et al. (2013). Brain regions responsible for tinnitus distress and loudness: a resting-state fMRI study. *PLoS ONE* 8:e67778. doi: 10.1371/journal.pone.0067778
- van der Loo, E., Gais, S., Congedo, M., Vanneste, S., Plazier, M., Menovsky, T., et al. (2009). Tinnitus intensity dependent gamma oscillations of the contralateral auditory cortex. *PLoS ONE* 4:e7396. doi: 10.1371/journal.pone.0007396
- Van Dijk, K. R., Hedden, T., Venkataraman, A., Evans, K. C., Lazar, S. W., and Buckner, R. L. (2010). Intrinsic functional connectivity as a tool for human connectomics: theory, properties, and optimization. *J. Neurophysiol.* 103, 297–321. doi: 10.1152/jn.00783.2009
- Vanneste, S., and De Ridder, D. (2015). Stress-related functional connectivity changes between auditory cortex and cingulate in tinnitus. *Brain Connect* 5, 371–383. doi: 10.1089/brain.2014.0255
- Vanneste, S., Focquaert, F., Van de Heyning, P., and De Ridder, D. (2011). Different resting state brain activity and functional connectivity in patients who respond and not respond to bifrontal tDCS for tinnitus suppression. *Exp. Brain Res.* 210, 217–227. doi: 10.1007/s00221-011-2617-z
- Weisz, N., Muller, S., Schlee, W., Dohrmann, K., Hartmann, T., and Elbert, T. (2007). The neural code of auditory phantom perception. *J. Neurosci.* 27, 1479–1484. doi: 10.1523/JNEUROSCI.3711-06.2007
- Yeterian, E. H., and Pandya, D. N. (1998). Corticostriatal connections of the superior temporal region in rhesus monkeys. *J. Compar. Neurol.* 399, 384–402.

**Conflict of Interest Statement:** The authors declare that the research was conducted in the absence of any commercial or financial relationships that could be construed as a potential conflict of interest.

Copyright © 2015 Hinkley, Mizuiri, Hong, Nagarajan and Cheung. This is an open-access article distributed under the terms of the Creative Commons Attribution License (CC BY). The use, distribution or reproduction in other forums is permitted, provided the original author(s) or licensor are credited and that the original publication in this journal is cited, in accordance with accepted academic practice. No use, distribution or reproduction is permitted which does not comply with these terms.